Punto medio en el borde posterior del foramen magnum.



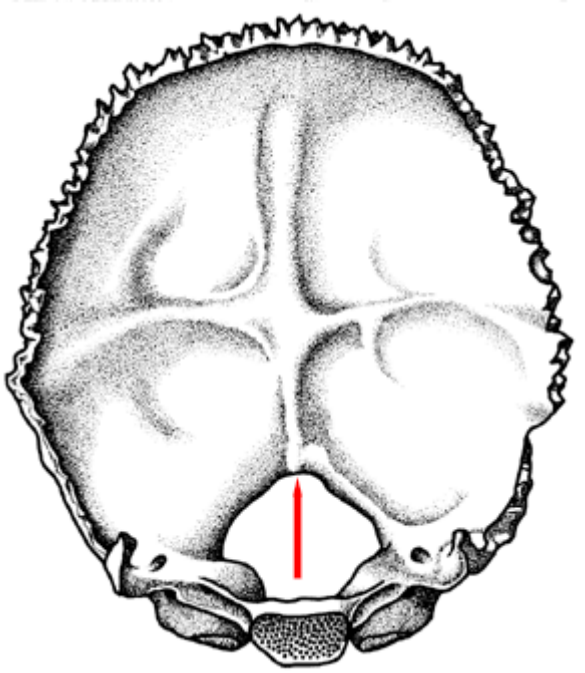

From:

<http://neurocirugiacontemporanea.com/> - Neurocirugía Contemporánea ISSN 1988-2661

Permanent link:

<http://neurocirugiacontemporanea.com/doku.php?id=opistion>

Last update: 2019/09/26 22:29

