

Escala de Helsinki

Mass lesion type(s)

Intracranial subdural hematoma 2

Intracerebral hemorrhage 2

Intracranial epidural hematoma -3

Mass lesion size

Hematoma volume > 25 cm³ 2

Intraventricular hemorrhage

Intraventricular hemorrhage 3

Suprasellar cisterns

Suprasellar cisterns

Normal 0

Compressed 1

Obliterated 5

Sum score -3 to 14 1).



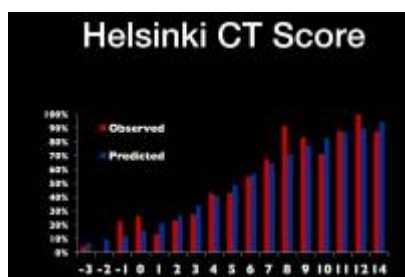

From:

<http://neurocirugiacontemporanea.com/> - Neurocirugía Contemporánea ISSN 1988-2661

Permanent link:

http://neurocirugiacontemporanea.com/doku.php?id=escala_de_helsinki

Last update: 2019/09/26 22:30

