Abordaje pterional para craneofaringioma

Abordaje pterional para craneofaringioma, desde el lado derecho



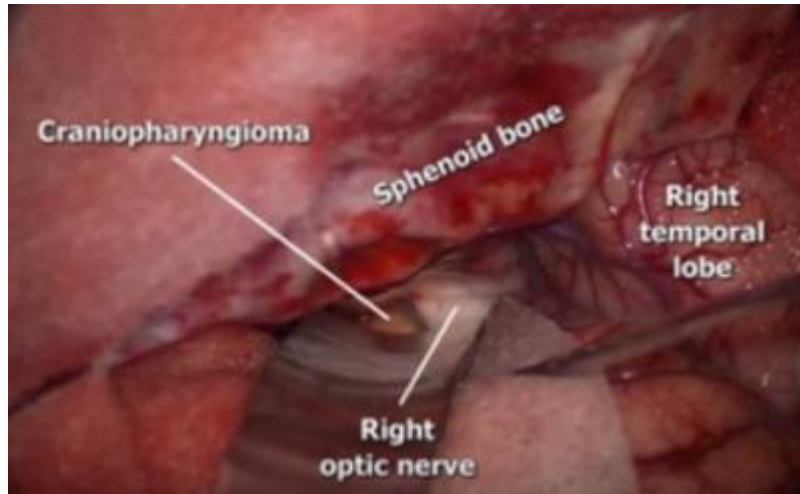

Videos

<html><iframe width="560" height="315" src="https://www.youtube.com/embed/VOi03Xz_IJ4" frameborder="0" allowfullscreen></iframe></html>

From:

<http://www.neurocirugiacontemporanea.com/> - Neurocirugía Contemporánea ISSN 1988-2661

Permanent link:

http://www.neurocirugiacontemporanea.com/doku.php?id=abordaje_pterional_para_craneofaringioma

Last update: 2019/09/26 22:29

